



## Dermatological Quiz

### Dr. Ka-ho Lau

MBBS(HK), FRCP(Glasg), FHKCP, FHKAM(Med)  
Yaumatei Dermatology Clinic, Social Hygiene Service



Dr. Ka-ho Lau



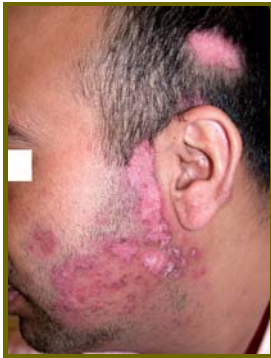

**Fig 1**  
*Lesions in the left side of the face*

A 40-year-old man developed this slightly itchy skin rash on his face after his business trip in Africa. Beside the skin rash on his face, his left parietal scalp was also affected with loss of hair. He did not have any systemic upset associated with the rash. He consulted his family doctor and received oral and topical antifungal treatment with no improvement.

#### Questions:

1. What is your diagnosis?
2. How will you confirm your clinical diagnosis?
3. How will you manage this patient?

*(See P. 35 for answers)*