



## Clinical Quiz

**Dr. KS Tai**

*Queen Mary Hospital*



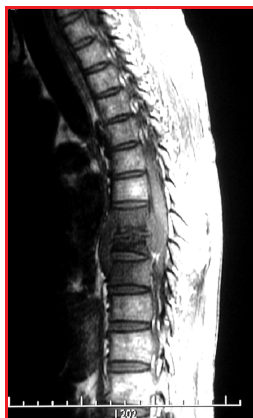

Figure 1. T1W image



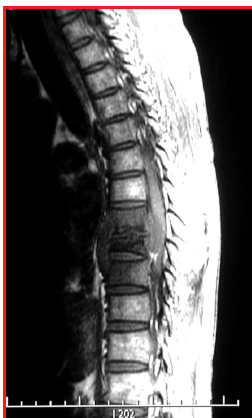

Figure 2. T2W image



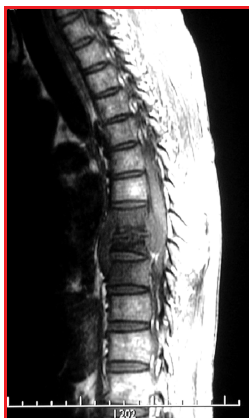

Figure 3. Post-contrast T1W image

### Clinical history:

- M/38.
- History of back pain for several months.
- Presented with increasing lower limb numbness in recent week, with lower limb weakness and difficulty in voiding.

### Question:

- What is the diagnosis?

*(See P.28 for answers)*